Ruthenium brachytherapy for iris melanoma

Emilia Zwolińska, MD¹, Lidia Główka, MD¹, Adam Chicheł, MD, PhD², Iwona Rospond-Kubiak, MD, PhD¹

Department of Ophthalmology, Poznań University of Medical Sciences, Poznań, Poland, ²Department of Brachytherapy, Greater Poland Cancer Center, Poznań, Poland

Abstract

Purpose: The study aimed to review the long-term outcomes of ruthenium brachytherapy for iris and iridociliary melanoma.

Material and methods: Medical records of patients who underwent ruthenium plaque treatment for iris and iridociliary melanoma at the Department of Ophthalmology, Poznań University of Medical Sciences, between 1999 and 2021 were retrospectively reviewed.

Results: We identified 24 patients, including 17 women and 7 men, with a median age of 61.5 years (range, 35-84 years). Median observation time before treatment was 3 months (range, 0-68 months). Nineteen (79%) patients received a treatment with 20 mm CCB plaque, 5 (21%) with 15 mm CCA plaque and 2 (8%) patients received total irradiation to the entire iridocorneal angle. Median follow-up was 67.5 months (range, 24-265 months). We noted one (4%) recurrence managed by irradiating the anterior segment. Twelve (50%) patients developed post-operative cataracts in a median time of 38 months following treatment, 5 (21%) required topical medications to control intraocular pressure, and one (4%) developed chronic macular edema (CME) that was managed with anti-VEGF therapy. Final visual acuity between 1.0 and 0.5 was observed for 16 (67%) patients, between 0.49-0.1 for 5 (21%) patients, and below 0.09 for 3 (12%) patients. Nine (37%) patients maintained final visual acuity stable; in 4 (17%) patients, it dropped more than 3 lines, and improved in 6 (25%) patients.

Conclusions: Ruthenium brachytherapy with standard applicators is an effective and safe way of treatment for iris and iridociliary melanoma. We observed no significant post-operative complications in a long-term observation.

> J Contemp Brachytherapy 2023; 15, 5: 344-349 DOI: https://doi.org/10.5114/jcb.2023.132401

Key words: malignant neoplasm, iris melanoma, eye, plaque brachytherapy, ruthenium brachytherapy.

Purpose

Uveal melanoma is the most frequent primary malignant intraocular tumor among adult population [1]. Although this tumor can be found in all parts of the uveal tract, iris location is the least common, with an incidence of 3-5% of all reported cases [2-4]. Iris lesions exhibit slow growth over time so to differentiate between nevus and melanoma can be challenging in some cases. Due to the low metastatic potential [5, 6], observation of suspicious naevi for documented growth is considered safe and standard procedure in most ocular oncology centers. Some years back, an ABCDEF guide was introduced to evaluate suspected iris lesions (A - age under 40 years, B - blood in anterior chamber, C - clock hour inferior, D - diffuse configuration, E - ectropion uveae, F - feathery margin) [7] and to help to determine their character. Moreover, gonioscopy and ultra-biomicroscopy (UBM) with assessment of iridocorneal angle (ICA) are included in the assessment of melanocytic iris lesions. ICA involvement significantly increases the risk of metastasis at 10 years [8].

Recent studies have added some insight into the iris melanoma genetic background. Van Poppelen et al. found that iris melanomas are a distinct sub-group of melanocytic lesions, harboring genetic mutations comparable to not only choroidal, but also cutaneous melanomas. These mutations include changes in genes: GNAQ, GNA11, EIF1AX, SF3B1, and BAP1. What is interesting, unlike in choroidal melanoma, the presence of BAP1 mutation does not influence the prognosis in the iris melanoma group [9].

Ruthenium-106 (¹⁰⁶Ru) plaque brachytherapy is a method of conservative therapy for iridociliary melanoma among other treatment options, such as local excision (iridocyclectomy), iodine-125 (¹²⁵I), palladium-103 (¹⁰³Pd) plaque brachytherapy, and proton beam radiation therapy (PBRT) [5, 6, 10-12]. Irradiation of iris tumor is considered a treatment of choice for lesions involving an angle with more than 2-clock hours, therefore non-resectable.

The aim of this study was to review the single-center long-term outcomes of ¹⁰⁶Ru brachytherapy for iris and iridociliary melanoma.

Address for correspondence: Iwona Rospond-Kubiak, Department of Ophthalmology, Poznań University Received: 14.07.2023 of Medical Sciences, 84 Szamarzewskiego St., 60-572 Poznań, 🗷 e-mail: irospondkubiak@ump.edu.pl

Accepted: 15.10.2023 Published: 26.10.2023

Material and methods

Medical records of patients who received ¹⁰⁶Ru plaque treatment for iridociliary melanoma at the Department of Ophthalmology, Poznań University of Medical Sciences between 1999 and 2021, were retrospectively reviewed. The diagnosis of iris melanoma in 20 patients (83%) was made after documented growth of the observed melanocytic lesion, and 3 patients (12%) presented with clinically evident signs of malignancy (hyphema, unilateral glaucoma). In one patient (4%), a biopsy of the lesion was performed due to atypical clinical presentation of the tumor confirming a spindle cell melanoma. Exclusion criteria were diagnosis of other malignancy confined to the iris (i.e., metastasis), tumor size exceeding CCB ¹⁰⁶Ru plaque diameter and patient inability to undergo a surgical procedure.

Surgical technique

Dose calculation was estimated with the depth of anterior chamber to deliver 80-100 Gy to the tumor base. If the tumor was extending to the angle, it was covered with a 20 mm or 15 mm ¹⁰⁶Ru plaque (Eckert & Ziegler BE-BIG GmbH, Berlin, Germany) with a 2 mm margin. Postoperatively, a contact lens was placed over the plaque. For tumors infiltrating the entire iridocorneal angle, the plaque was placed centrally on the cornea to irradiate the entire anterior segment, and then covered with conjunctival Gundersen flap. After plaque removal, all patients were observed following the same routine, starting on the seventh post-surgical day. Cataract removal, if necessary, was a standard phacoemulsification procedure, with an in-bag single-piece acrylic lens implantation.

Results

We identified 24 patients with iris and iridociliary melanoma. Their demographic features are listed in Table 1. The median time of observation prior to treatment was 3 months (range, 0-68 months). Twenty-three tumors (96%) were melanocytic and one (4%) was amelanotic. The median height of the tumor was 1.85 mm (range, 0.4-3.0 mm). Eight tumors (33%) extended to the iridocorneal angle. Based on the AJCC 8th edition classification for iris melanoma, 15 tumors (62%) were graded T1a, one (4%) was T1b, 6 (25%) were T2a, and 2 tumors (8%) were graded T2c.

After melanoma diagnosis, 19 (79%) patients received treatment with 20 mm CCB plaque, and 5 patients (21%) were treated with 15 mm CCA plaque. One patient (4%) received primary total irradiation to the iridocorneal angle due to an extensive iridocorneal angle invasion. The median sclerocorneal dose (to the base) was 238 Gy (range, 165-348 Gy), the median dose to the base of the iris tumor (apical dose) was 94 Gy (range, 83-108 Gy). Table 2 presents the tumor height, doses received by tumor and sclera, and time of irradiation for 22 patients. Two patients lacked complete dosimetric data due to an archival data loss in the past, and were not included in the table. Figures 1-3 show the follow-up pictures of the patients before and/or after irradiation with ¹⁰⁶Ru plaque.

The median follow-up time was 67.5 months (range, 24-265 months). We noted one (4%) recurrence of a dif-

fuse iris melanoma 2 years post-primary treatment that was managed with an subsequent irradiation of the whole anterior segment. Five years after the second procedure and cataract removal, the eye is salvaged with no sign of local recurrence and maintains the vision of 0.8 with topical anti-glaucomatous medication.

We observed one case of mild keratopathy (Figure 1) in a patient treated with CCB plaque in 1997, which was stable over the years. The patient declined cataract surgery.

Twelve (50%) patients developed post-operative cataract in the median time of 38 months following treatment, and no case of bullous keratopathy post-cataract removal was observed. Five patients (21%) required temporary topical medications to control intra-ocular pressure (IOP), with the IOP rise in median post-surgery time of 14 months (range, 2-45 months). One patient (4%) developed chronic macular edema (CME) 19 months post-treatment, which was completely resolved with anti-VEGF therapy. The final outcomes regarding best corrected visual acuity (BCVA) are listed in Table 3. The final BCVA was between 1.0 and 0.5 for 16 (67%) patients, between 0.49-0.1 for 5 (21%) patients, and below 0.09 for 3 (12%) patients. Nine patients (37%) maintained initial visual acuity; it dropped more than 3 lines for 4 patients (17%) and improved in 6 patients (25%). No patient developed distant metastases by the end of the study.

Discussion

This was a single-center analysis evaluating longterm outcomes of ruthenium plaque treatment for iris melanoma. The major strength of our study is a long follow-up period of 67 months, which demonstrated good functional outcomes with standard shape of applicators used. The main weakness of the study is a relatively small number of studied patients.

 Table 1. Demographic features (N = 24)

Feature	n (%)
Gender	
Females	17 (71)
Males	7 (29)
Age (years), mean (median, range)	60.8 (61.5, 35-84)
Race	
Caucasian	24 (100)
African	0
Hispanic	0
Asian	0
Other	0
Iris color	
Blue	17 (71)
Green	4 (17)
Brown	3 (12)
Eye	
Right	11 (46)
Left	13 (54)

No.	Tumor height (mm)	Dose to sclera (Gy)	Apical dose (Gy)	Time of irradiation (h)	
1	0.4	215 83		29	
2	1.7	245	107	43	
3	1.5	200	89	26	
4	1.4	190	93	29	
5	1.7	1.7 185 83		29	
6	3.0	320	92	46	
7	2.3	3 285 106		43	
8	2.0	250	102	29	
9	1.5	205	101	24	
10	1.4	165	84	29	
11	1.4	167	81	29	
12	2.0	200	80	53	
13	2.5	294	98	43	
14	2.4	260	90	41	
15	2.0	250	107	46	
16	2.0	235	101	46	
17	1.1	165	88	26	
18	2.9	368	108	43	
19	1.7	240	105	43	
20	1.3	200	100	19	
21	2.7	300	94	48	
22	2.6	250	83	29	

Table 2. Dosimetric data for the tumor apex and adjacent scleral tissue

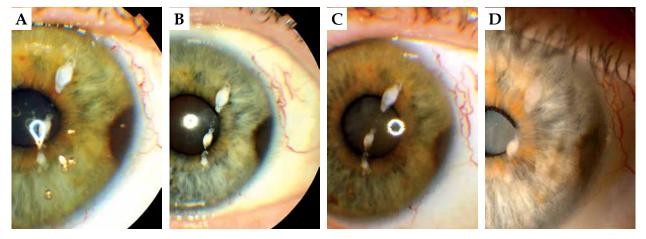

Fig. 1. 63-year-old woman, ¹⁰⁶Ru brachytherapy in 1998. A) Slit-lamp photography of pigmented lesion in 2008; B) 2014; C) 2018; D) 2022. Best corrected visual acuity (BCVA) in 2023 – HM (declined cataract surgery). Note: Stable keratopathy

Of note, due to low incidence of iris and iridociliary melanoma, there are few articles on this subject in the literature, and most reported groups are not homogenous in terms of iridocorneal angle involvement. The median group size was 27 patients (range, 11-144 patients) [10]. The concept of irradiating iris tumor with a radioactive plaque is not new, it dates back to 1994 when Shields et al. presented a novel treatment method with ¹²⁵I plaque for non-resectable iris melanoma adopted from posterior uveal melanoma management [13]. Since then, different types of plaques and radionuclides were used for irradiating iris tumors, showing satisfying outcomes [6, 11-18]. However, in a systematic review on plaque brachytherapy for iris and iridociliary melanoma by Karimi *et al.*, there were only 12 papers included [10]. Different authors described the use of ¹²⁵I, ¹⁰³Pd, and ¹⁰⁶Ru plaques in the management of iris melanomas [6, 11, 15, 17-21]. Various shapes of applicators were used, including round [15-17, 21, 22] and notched plaques [13, 16, 17]. The COMS plaques (¹²⁵I, ¹⁰³Pd) are utilized after a placement of amniotic membrane to protect the cornea. However, this is not necessary with ruthenium plaques.

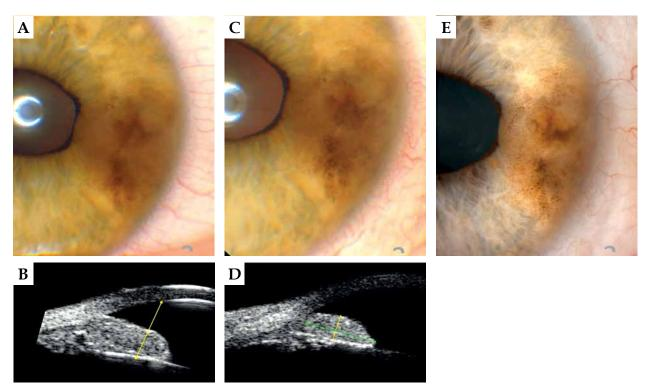

Fig. 2. 37-year-old woman, first visit and follow-up after ¹⁰⁶Ru irradiation in 2019. A) 2019, slit-lamp photography of a pigmented lesion of the iris; B) The same visit, ultra-biomicroscopy (UBM); C, D) 2021, after irradiation, the same visit; E) 2022, tumor regression

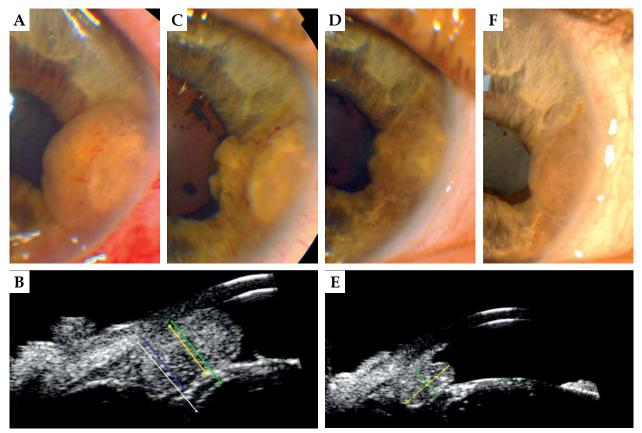

Fig. 3. 46-year-old man, ¹⁰⁶Ru brachytherapy in 2019. A) Slit-lamp photography of the iris melanoma before treatment; B) ultra-biomicroscopy (UBM) before treatment; C) The same year, 6 months after irradiation, tumor regression; D, E) 2021; F) 2022. Best corrected visual acuity (BCVA) in 2023 – 0.4

Initial BCVA	1.0-0.5 (n = 20)	$0.4-0.1 \ (n=1)$	< 0.1 (n = 3)
Drop of \geq 3 lines (<i>n</i>)	4	0	0
Stable (n)	13	0	3
Increase in lines (n)	3	1	0

Table 4. Post-treatment complications after use of different plaque radionuclides for iridociliary melanoma. Comparison of our results with results from the literature [6, 11, 14-18, 20]

Complication	¹⁰⁶ Ru	125	¹⁰³ Pd	Our results
Post-treatment cataract (%)	36-84	61-75	44-71	50
Post-treatment glaucoma (%)	36-84	17-33	2-29	21
Local recurrence (%)	0-5	0-8	0-4.1	4

Post-treatment cataract is the most common complication, and it affects 36-86% of all treated patients [10]. There has been a concern over the years of the corneal endothelium cell loss during the surgery, making the removal of the cataract somewhat a risky procedure. However, this concept has long been eliminated [23]; the cataract is normally removed safely with no major problems, and so was our experience. Nonetheless, 2 patients with the lowest BCVA in our group (below 0.09) were the ones who declined cataract removal.

Post-irradiation glaucoma is observed in 2-33% of all eyes treated with plaque placement [10]. In our group, this was well-controlled with topical therapy. The incidence of post-operative cataract and glaucoma in our study group are comparable to those found in the literature (Table 4).

The incidence of a local recurrence of post-plaque irradiation of an iris tumor is 0-8% [6, 15, 16, 18-20, 22] according to different reports. This can be very much dependent on the degree of angle involvement before the treatment, as some tumors tend to spread via the irido-corneal angle accounting for late recurrences.

We observed 2 quite rare complications, i.e., macular edema and superficial keratopathy (both single-case). They were also described by other authors with incidental occurrence [6, 16].

PBRT, as an alternative to plaque brachytherapy for iris and iridociliary melanoma management, has been used since 1993 and was first described by Damato *et al.* [24].

In terms of the incidence of 3 main post-operative complications, such as post-irradiation cataract, glaucoma, and local recurrence, the values are 20-47%, 3.4-31%, and 3.3-8%, respectively [24-26]. They do not diverge much from the results obtained with plaque therapy. Damato et al. presented the results of 155 iris melanomas treated with PBRT with a recurrence rate of 5.6%. Although it is comparable to previously mentioned results for plaque treatment, the authors emphasized that in such treatment, it is important not to underestimate tumor margins during the initial planning [27]. In our series, the use of ¹⁰⁶Ru plaques of 2 sizes allowed to cover the tumor itself and the adjacent part of the ciliary body (or the whole segment with CCB plaque in diffuse cases), with the secured margins of the clinically visible tumor resulting in only one recurrence in the median

time of 67.5 months. There has been some concern that PBRT might work better in diffuse iris melanoma cases, but if the whole anterior segment is irradiated, there might be a post-operative limbal stem cell deficiency leading to keratopathy [28]. This could be prevented by harvesting limbal stem cells before irradiation and subsequent autograft [29]. We did not observe such changes in our patients, and the only keratopathy in our group was presented as a line at the previously placed plaque margin.

Conclusions

Ruthenium-106 brachytherapy offers an effective way of treatment for iris and iridociliary melanoma, with a very low-rate of recurrence and acceptable level of maintained visual acuity in the treated eye. No major post-operative complications occurred in our study group during the long-term observation. The minor complications, such as post-irradiation cataract or rise of intraocular pressure, were easy to control and did not affect the final outcomes.

Disclosure

The authors report no conflict of interest.

References

- 1. Harbour JW, Correa MZ. Uveal melanoma: Biology and management [Internet]. Bernicker EH (Ed.). Springer, Switzerland; pp. 3-12 (Springer Nature). Available from: https://books.google.pl/books?id=yok7EAAAQBAJ&pg=PA3&redir_esc=y#v=onepage&q&f=false
- 2. Jensen OA. Malignant melanomas of the human uvea: 25-year follow-up of cases in Denmark, 1943-1952. *Acta Ophthalmol (Copenh)* 2009; 60: 161-182.
- Shields CL, Shields JA, Materin M et al. Risk factors for metastasis in 169 consecutive patients. *Ophthalmology* 2001; 108: 172-178.
- 4. Shields CL, Kaliki S, Furuta M et al. Clinical spectrum and prognosis of uveal melanoma based on age at presentation in 8,033 cases. *Retina* 2012; 32: 1363-1372.
- Shields CL, Kels JG, Shields JA. Melanoma of the eye: Revealing hidden secrets, one at a time. *Clin Dermatol* 2015; 33: 183-196.
- Marinkovic M, Horeweg N, Laman MS et al. Ruthenium-106 brachytherapy for iris and iridociliary melanomas. *Br J Ophthalmol* 2018; 102: 1154-1159.

- Shields CL, Kaliki S, Hutchinson A et al. Iris nevus growth into melanoma: Analysis of 1611 consecutive eyes. *Ophthalmology* 2013; 120: 766-772.
- Shields CL. Metastasis of uveal melanoma millimeterby-millimeter in 8033 consecutive eyes. *Arch Ophthalmol* 2009; 127: 989.
- van Poppelen NM, Vaarwater J, Mudhar HS et al. Genetic background of iris melanomas and iris melanocytic tumors of uncertain malignant potential. *Ophthalmology* 2018; 125: 904-912.
- Karimi S, Arabi A, Shahraki T. Plaque brachytherapy in iris and iridociliary melanoma: a systematic review of efficacy and complications. J Contemp Brachytherapy 2021; 13: 46-50.
- Fernandes BF, Krema H, Fulda E et al. Management of iris melanomas with 125Iodine plaque radiotherapy. *Am J Ophthalmol* 2010; 149: 70-76.e2.
- Chaugule SS, Finger PT. Regression patterns of iris melanoma after Palladium-103 (103Pd) plaque brachytherapy. *Ophthalmology* 2017; 124: 1023-1030.
- 13. Shields CL, Shields JA, De Potter P et al. Treatment of non-resectable malignant iris tumours with custom designed plaque radiotherapy. *Br J Ophthalmol* 1995; 79: 306-312.
- Agraval U, Sobti M, Russell HC et al. Use of Ruthenium-106 brachytherapy for iris melanoma: The Scottish experience. *Br J Ophthalmol* 2018; 102: 74-78.
- 15. Razzaq L, Keunen JEE, Schalij-Delfos NE et al. Ruthenium plaque radiation therapy for iris and iridociliary melanomas. *Acta Ophthalmol (Copenh)* 2012; 90: 291-296.
- Tsimpida M, Hungerford J, Arora A et al. Plaque radiotherapy treatment with ruthenium-106 for iris malignant melanoma. *Eye* 2011; 25: 1607-1611.
- Shields CL, Shah SU, Bianciotto CG et al. Iris melanoma management with Iodine-125 plaque radiotherapy in 144 patients: Impact of melanoma-related glaucoma on outcomes. *Ophthalmology* 2013; 120: 55-61.
- Finger PT, Tomar AS, Chin KJ. Palladium-103 plaque therapy for multifocal iris melanoma: Radiation of the entire anterior segment of the eye. *Eur J Ophthalmol* 2021; 31: 1375-1383.
- 19. Razzaq L, Keunen JEE, Schalij-Delfos NE et al. Ruthenium plaque radiation therapy for iris and iridociliary melanomas. *Acta Ophthalmol (Copenh)* 2012; 90: 291-296.
- Chaugule SS, Finger PT. Regression patterns of iris melanoma after Palladium-103 (103Pd) plaque brachytherapy. *Oph-thalmology* 2017; 124: 1023-1030.
- Yousef YA, Finger PT. Lack of radiation maculopathy after Palladium-103 plaque radiotherapy for iris melanoma. *Int J Radiat Oncol* 2012; 83: 1107-1112.
- Finger PT. Plaque radiation therapy for malignant melanoma of the iris and ciliary body. *Am J Ophthalmol* 2001; 132: 328-335.
- Wachtlin J, Bechrakis NE, Schueler AO et al. Phacoemulsification following treatment of choroidal melanoma. *Graefes Arch Clin Exp Ophthalmol* 2000; 238: 942-948.
- Damato B, Kacperek A, Chopra M et al. Proton beam radiotherapy of iris melanoma. Int J Radiat Oncol 2005; 63: 109-115.
- Hauzinger JA, Blatsios G, Haas G et al. Proton beam radiation for iris melanoma: case series and review of literature. *BMJ Open Ophthalmol* 2021; 6: e000683.
- Thariat J, Rahmi A, Salleron J et al. Proton beam therapy for iris melanomas in 107 patients. *Ophthalmology* 2018; 125: 606-614.
- Sandinha MT, Kacperek A, Errington RD et al. Recurrence of iris melanoma after proton beam therapy. *Br J Ophthalmol* 2014; 98: 484-487.
- Konstantinidis L, Roberts D, Errington RD et al. Whole anterior segment proton beam radiotherapy for diffuse iris melanoma. Br J Ophthalmol 2013; 97: 471-474.

29. Leblanc A, Lumbroso-Le Rouic L, Desjardins L et al. Diffuse iris melanoma: Conservative treatment with proton beam therapy after limbal stem cell preservation or enucleation? *Ocul Oncol Pathol* 2019; 5: 396-401.